SHEEP



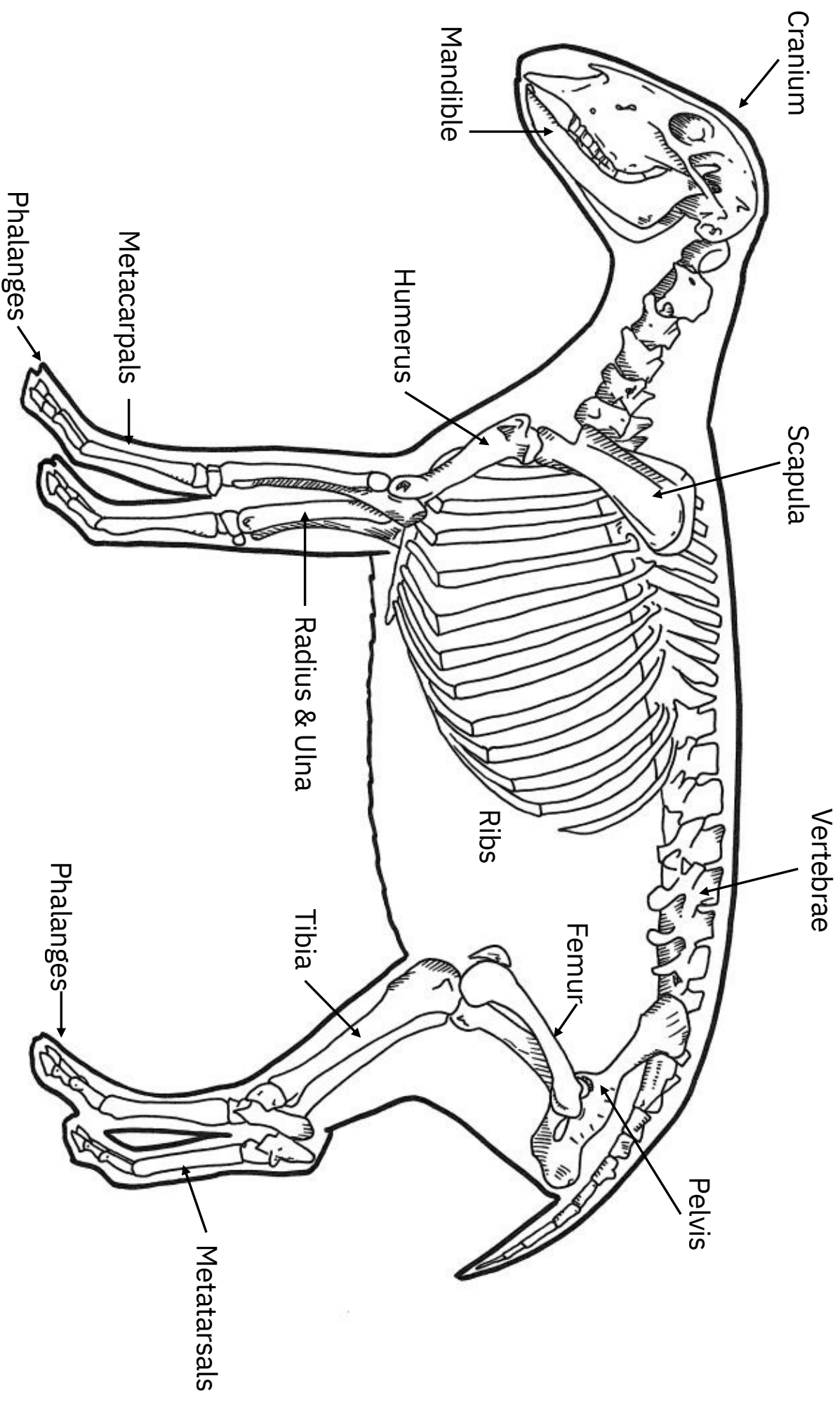

SHEEP



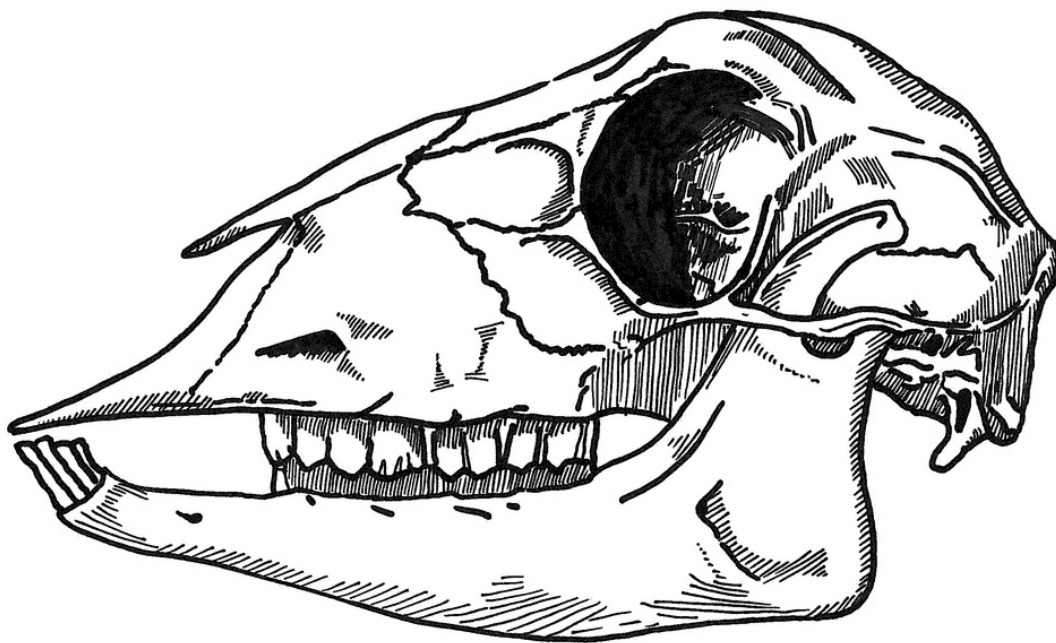

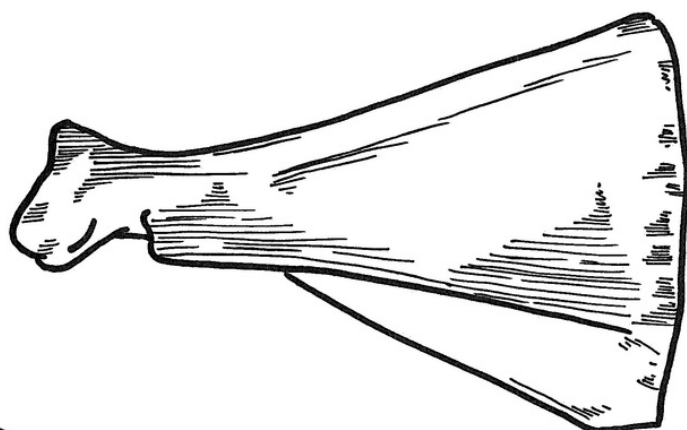

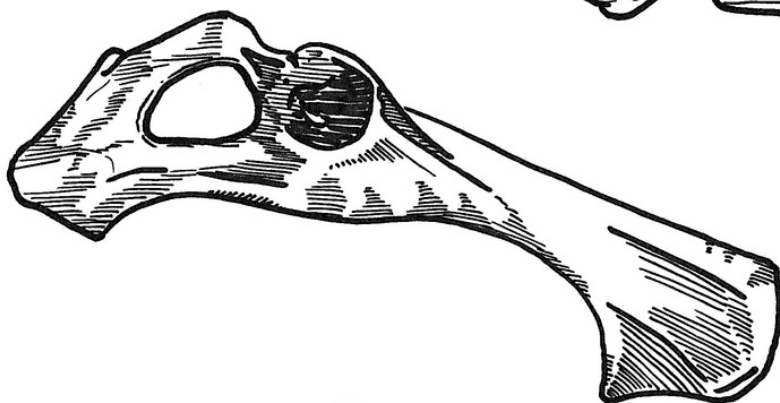

SHEEP - FORE LIMB



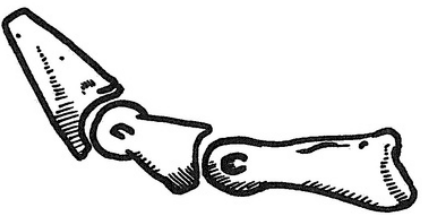

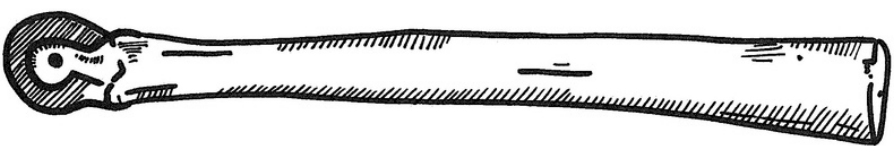

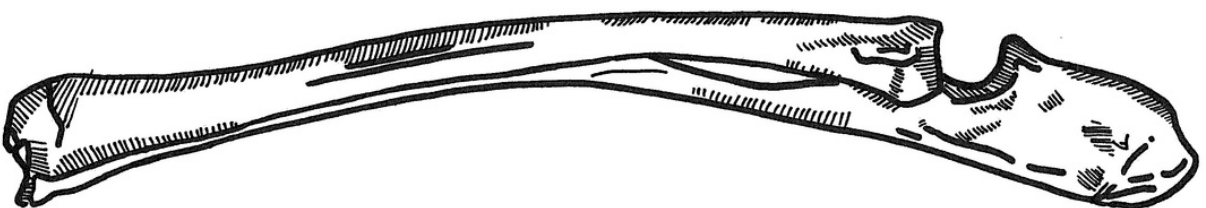

SHEEP - HIND LIMB



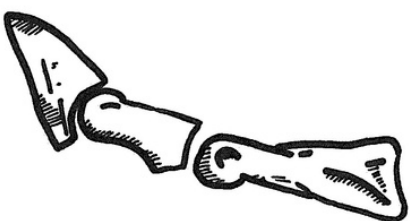

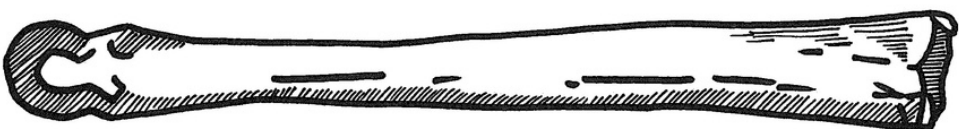

Rat skeleton



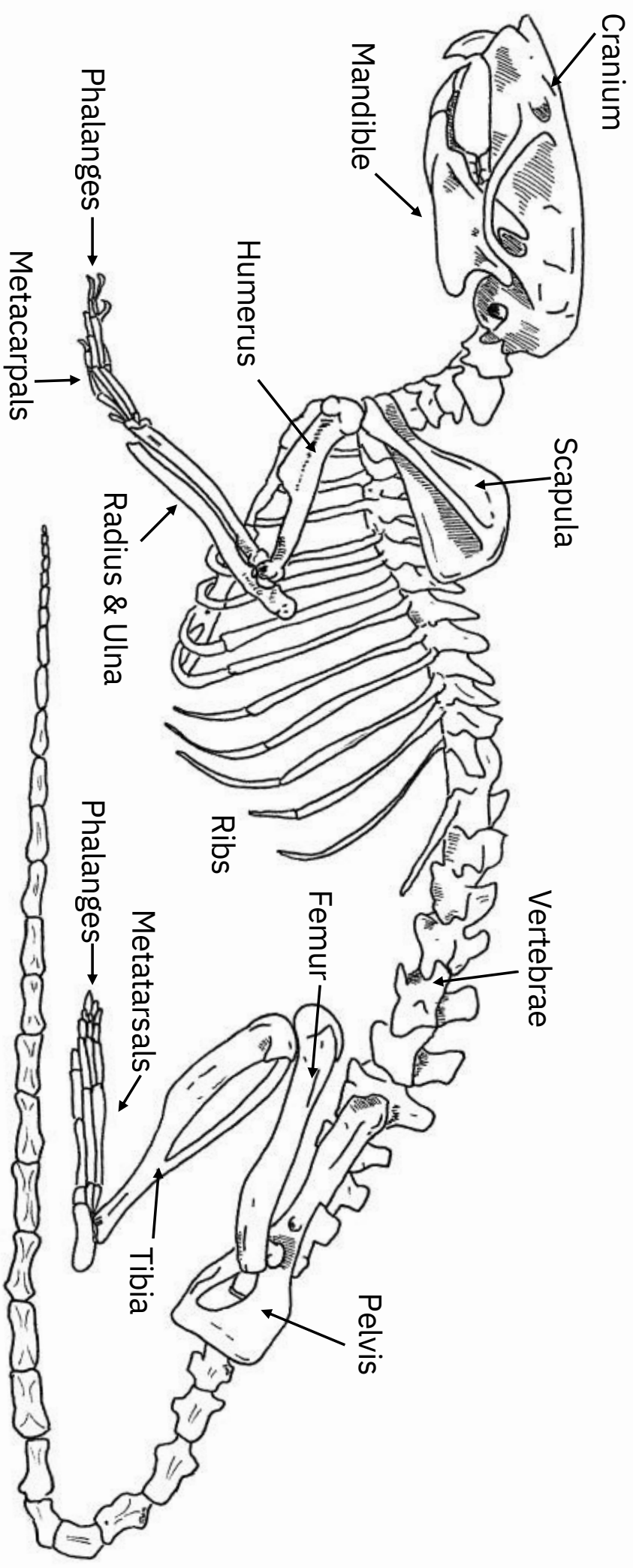

RAT



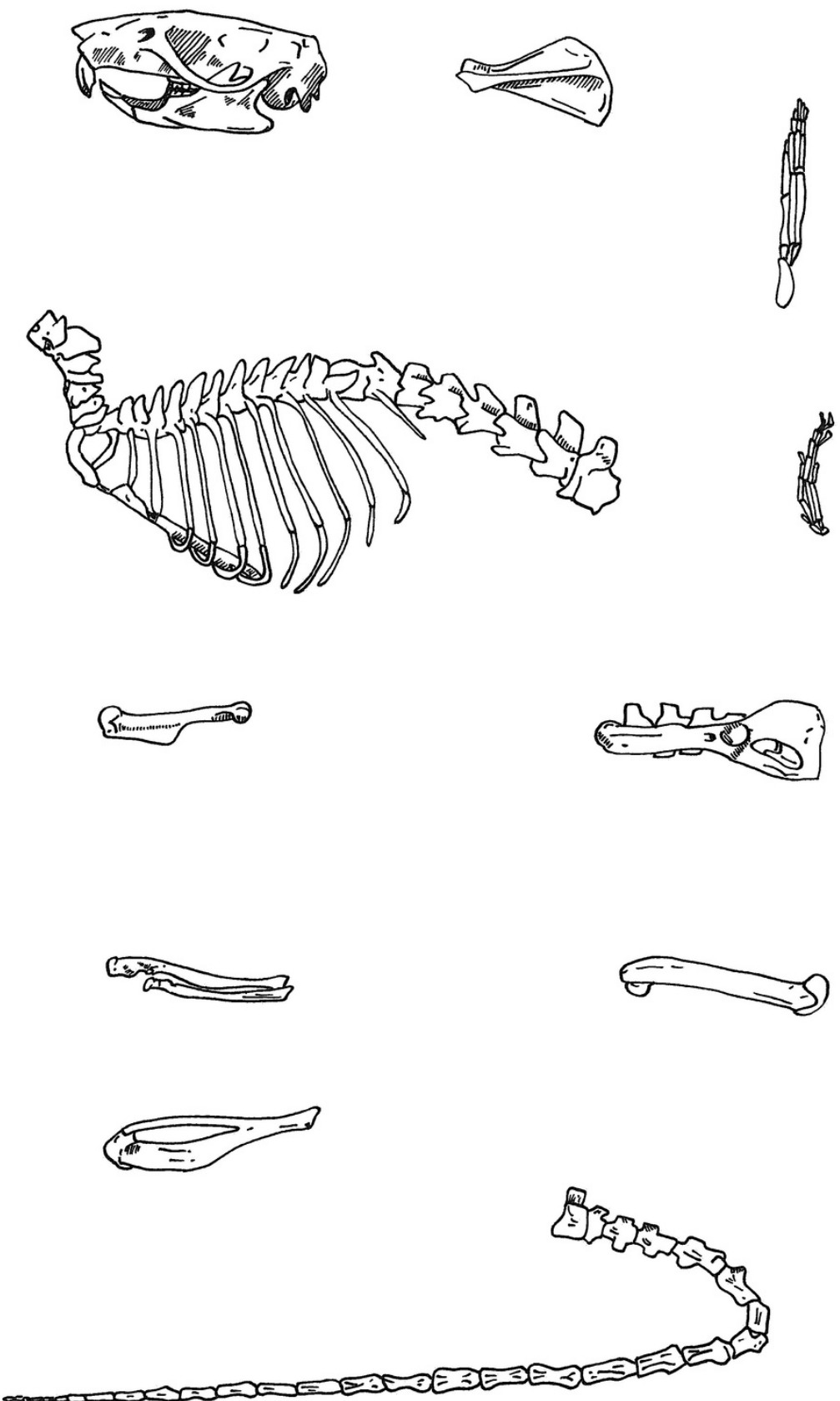

RABBIT



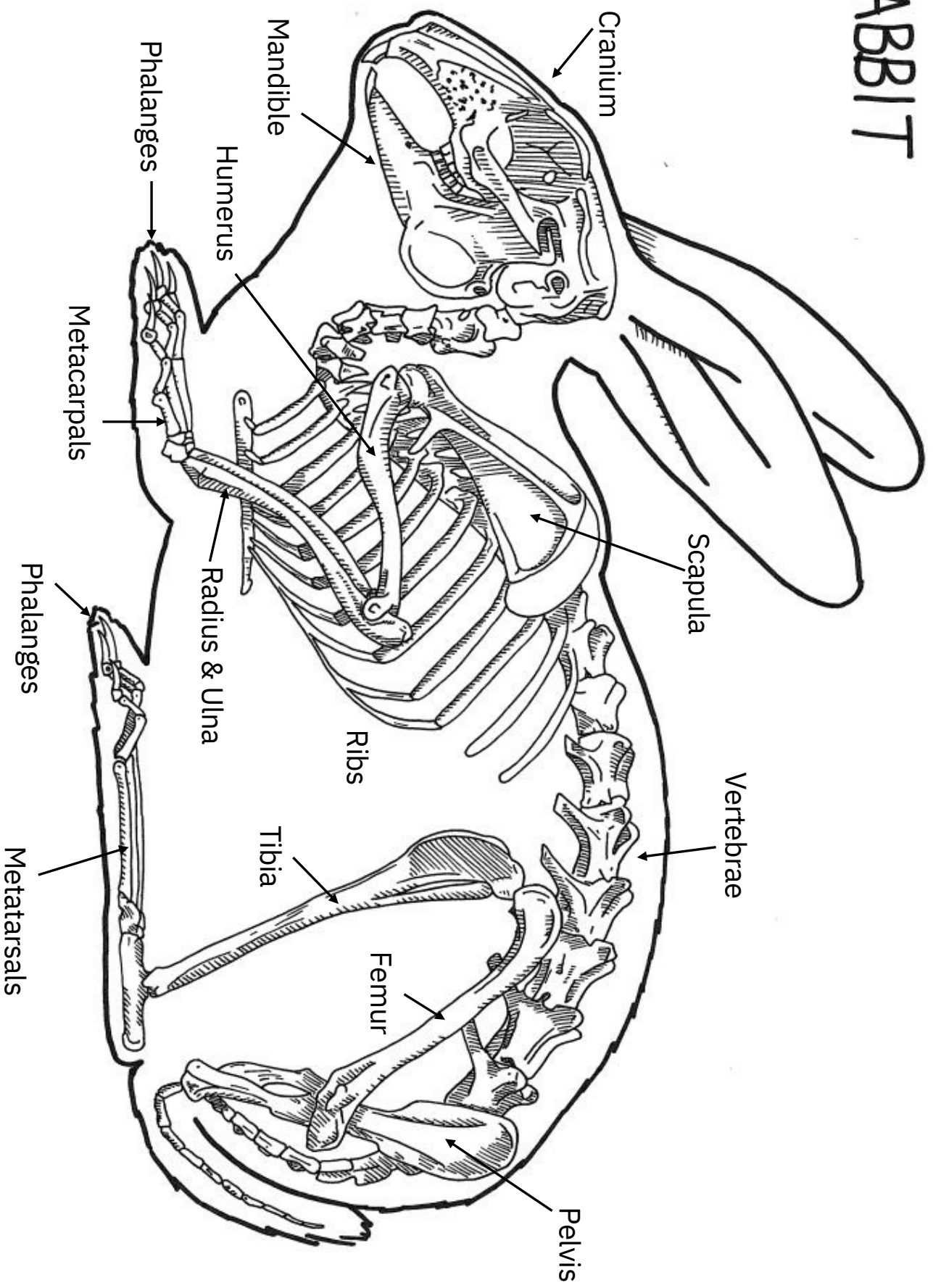

RABBIT



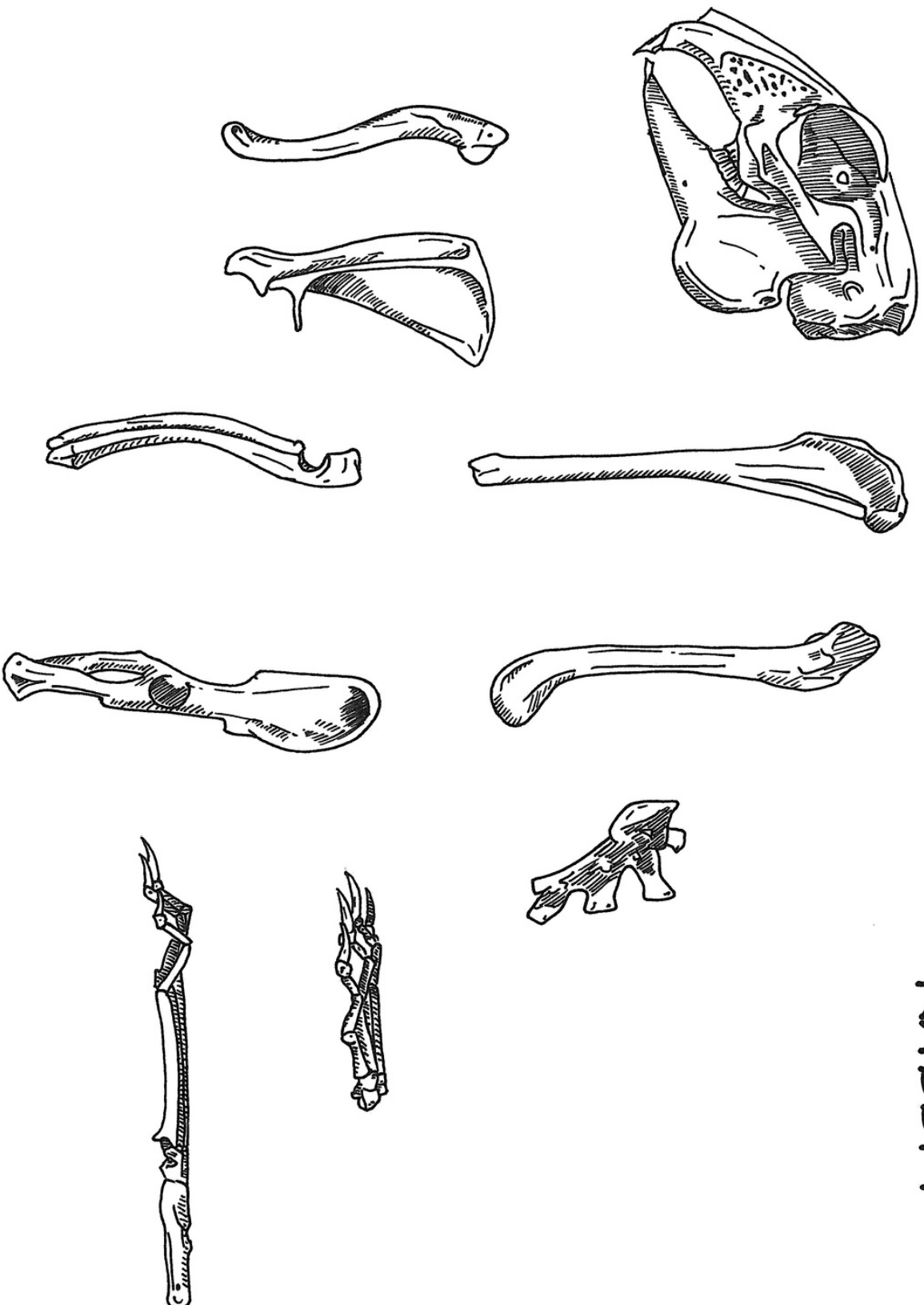

RABBIT



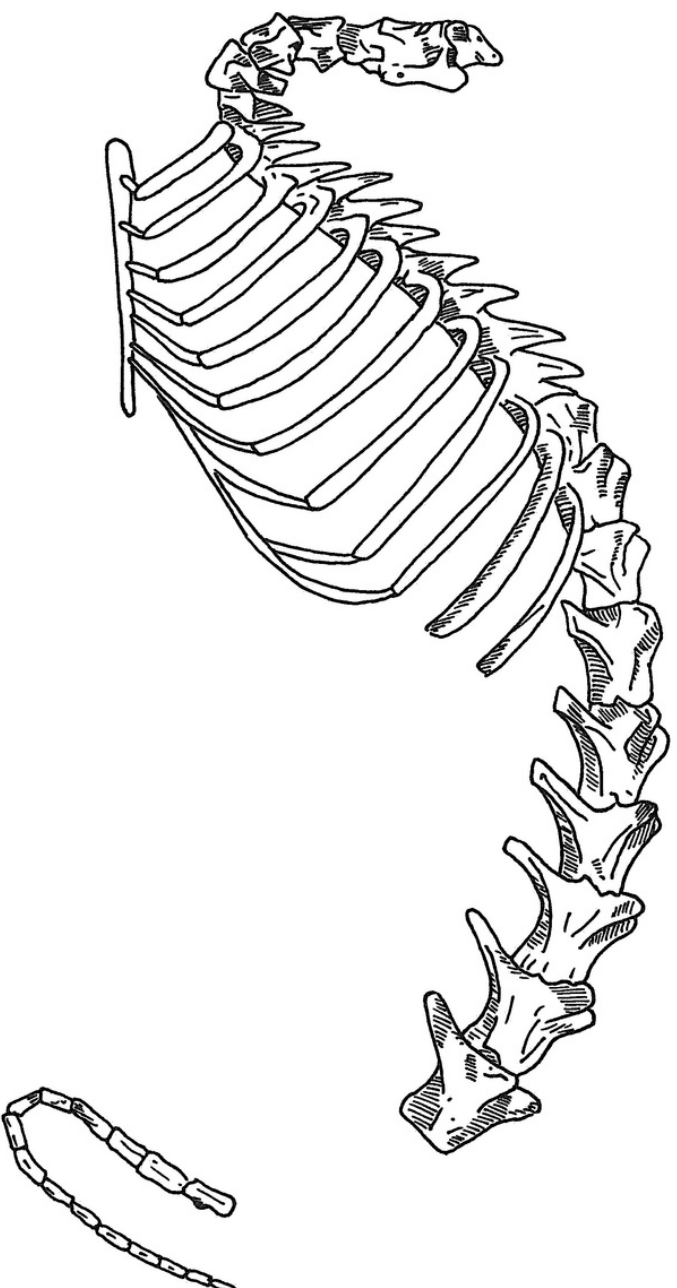

Human

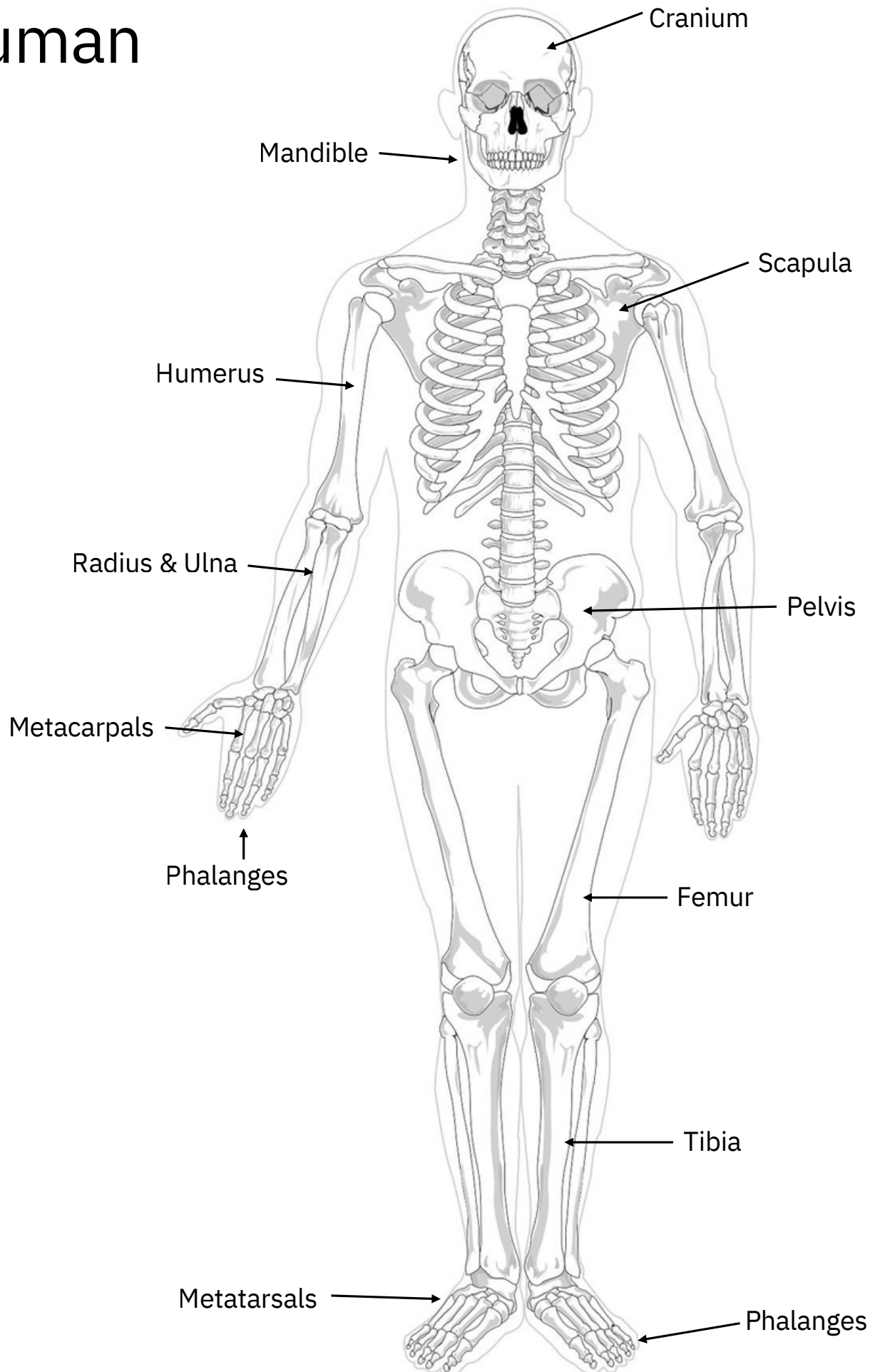

EAGLE

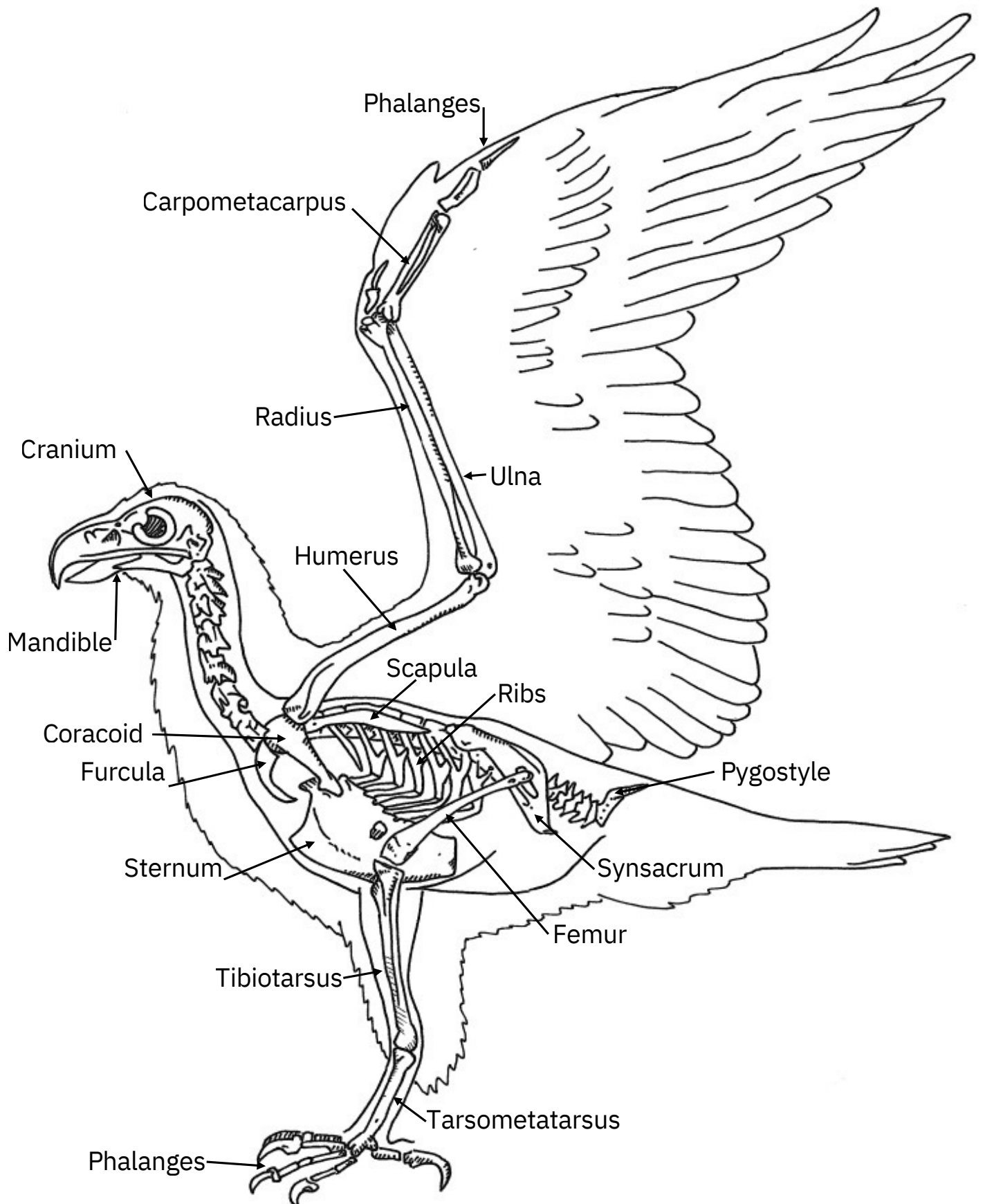

EAGLE





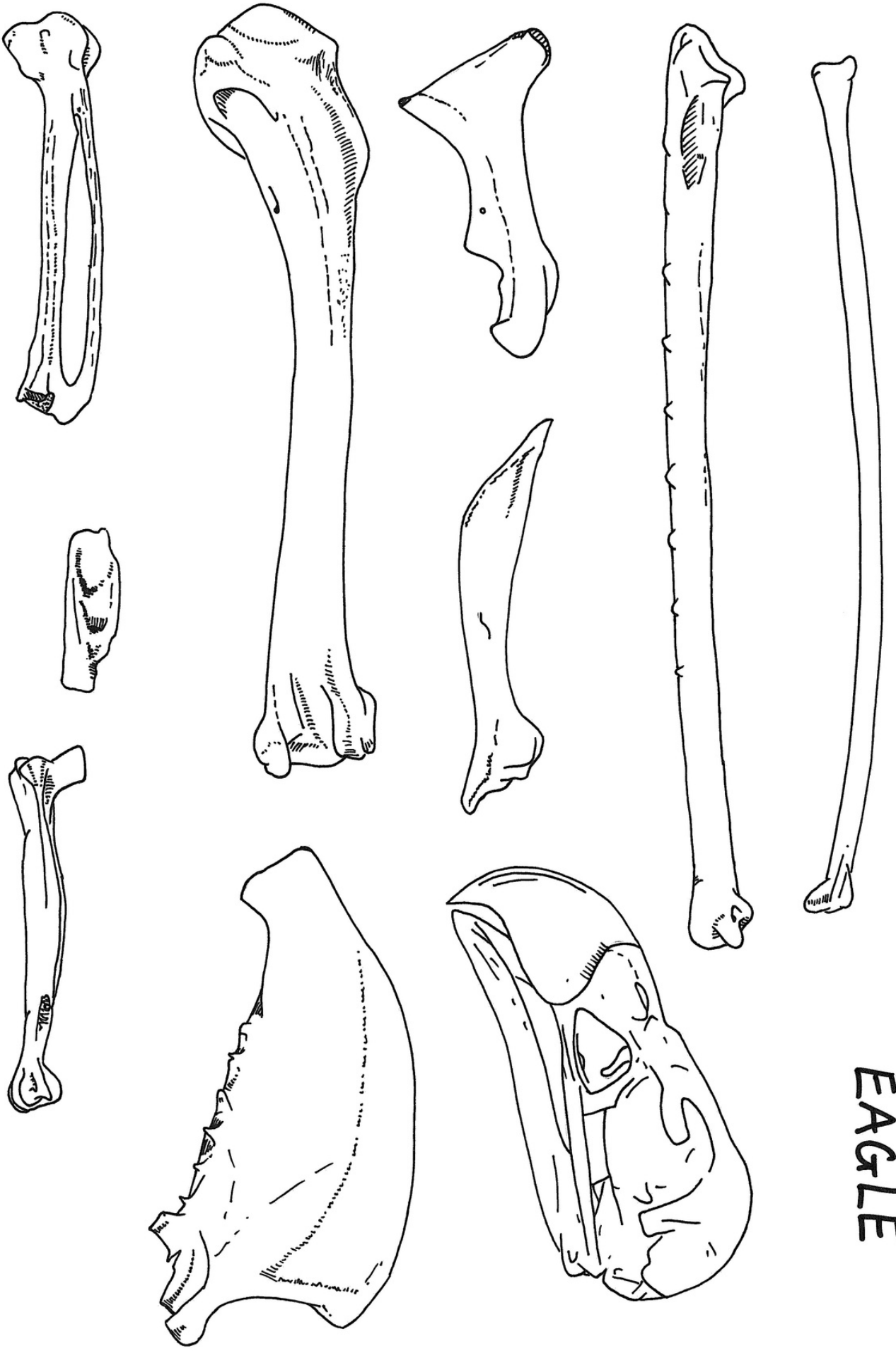

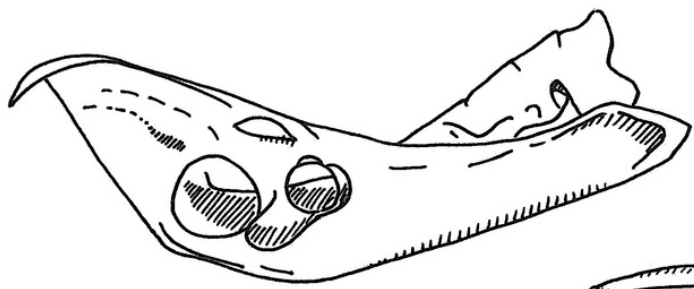

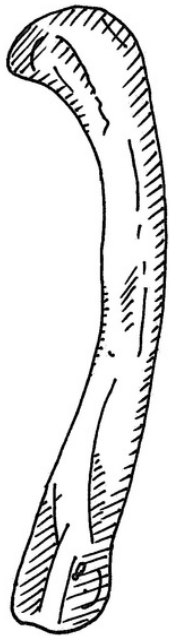

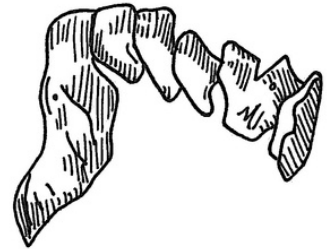

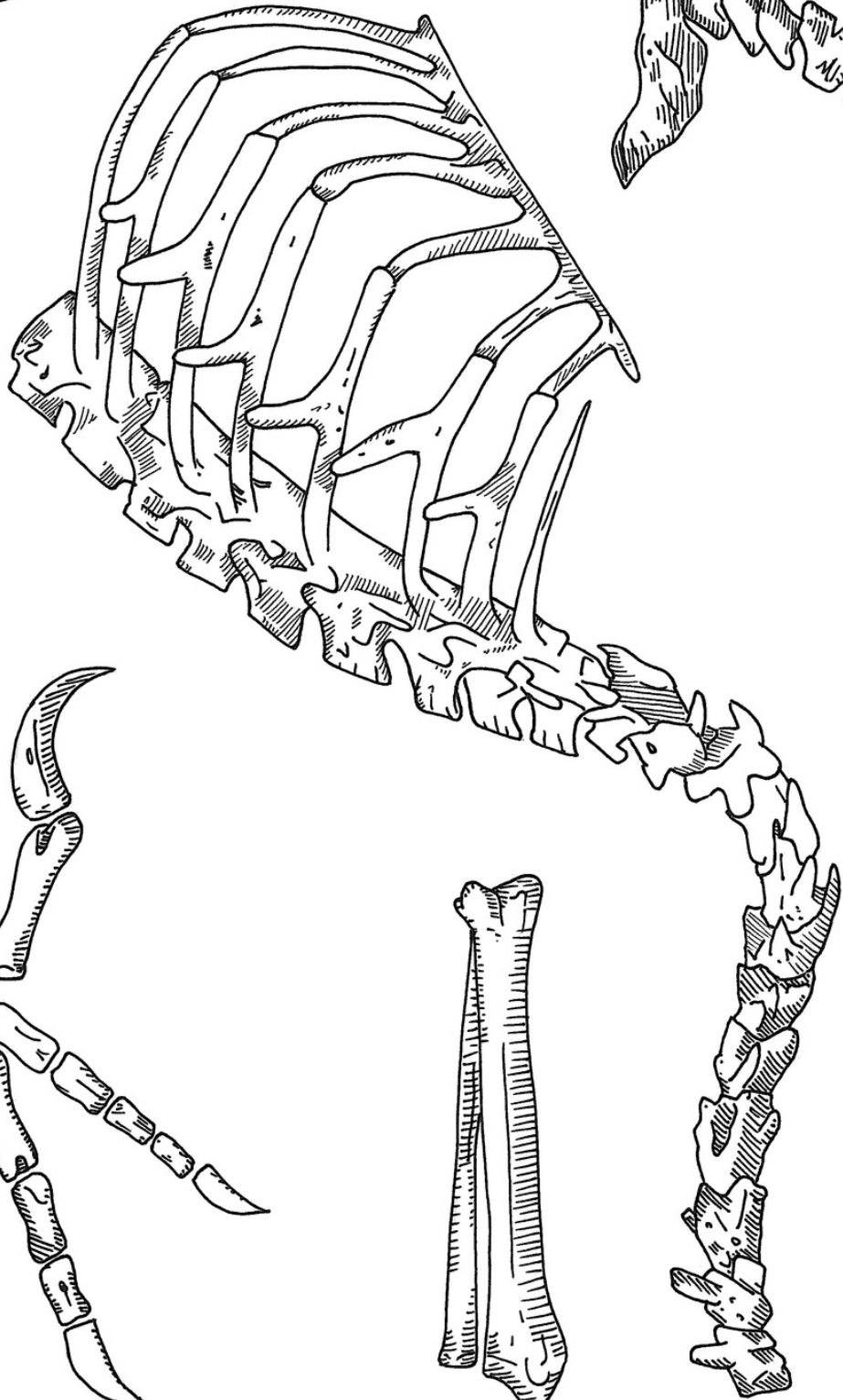

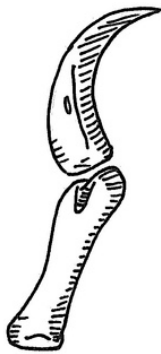

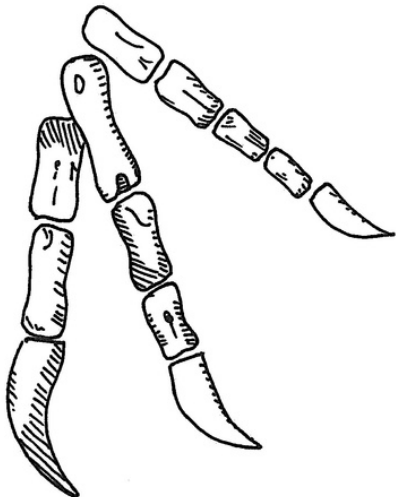

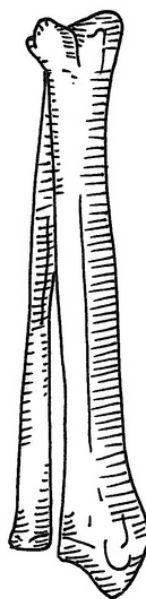

CHICKEN



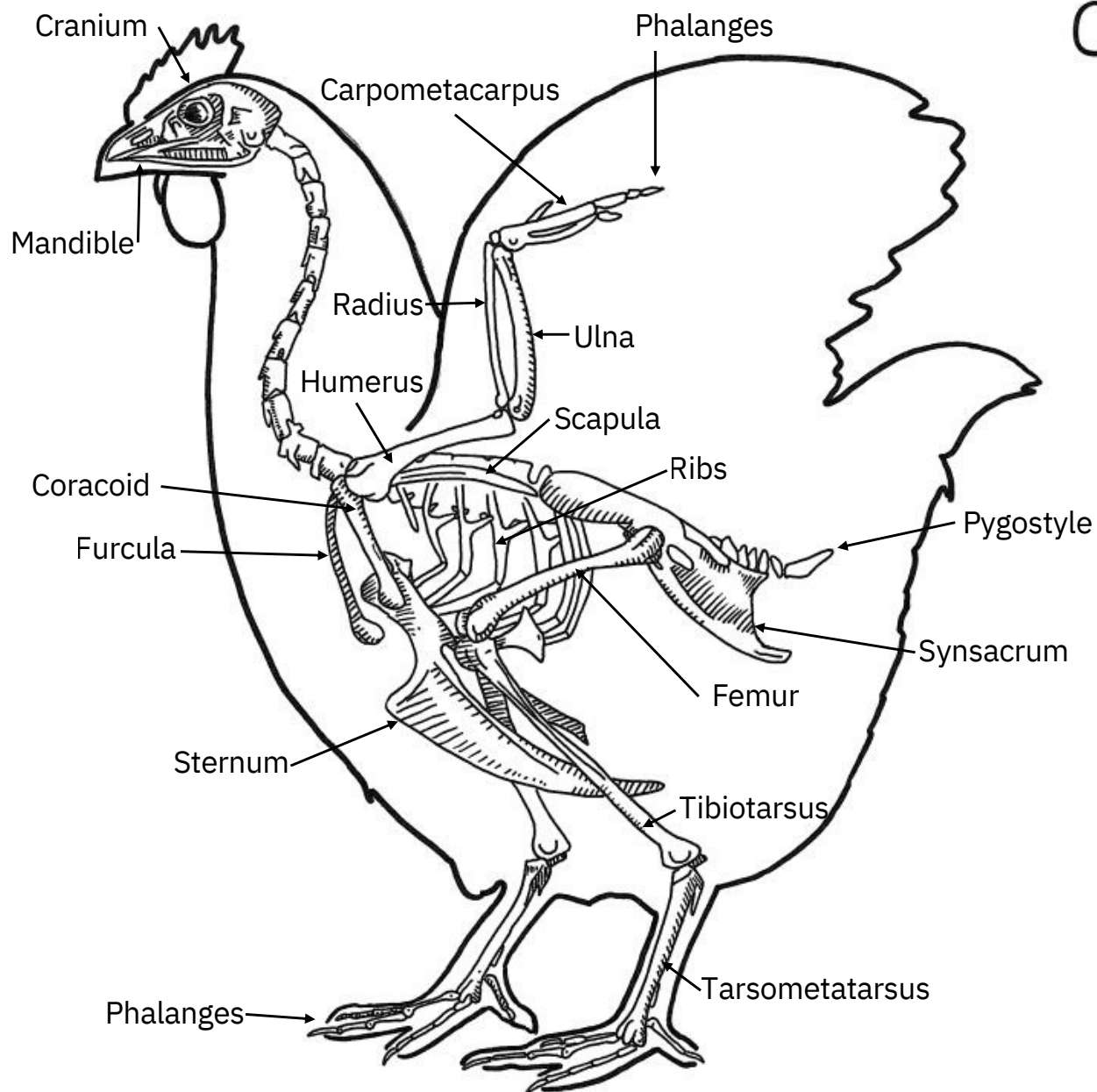

A collection of 20 line drawings of chicken bones, arranged in a circular pattern. The bones include: a long, thin bone (likely a rib or wing bone) at the top left; a small, curved bone (likely a rib) at the top center; a large, curved bone (likely a rib) at the top right; a large, complex bone (likely a wing bone) at the center; a large, curved bone (likely a rib) at the bottom right; a large, complex bone (likely a wing bone) at the bottom center; a large, curved bone (likely a rib) at the bottom left; a small, curved bone (likely a rib) at the bottom center; a long, thin bone (likely a rib or wing bone) at the bottom left; a small, curved bone (likely a rib) at the bottom center; a large, curved bone (likely a rib) at the bottom right; a large, complex bone (likely a wing bone) at the center; a large, curved bone (likely a rib) at the top right; a small, curved bone (likely a rib) at the top center; a long, thin bone (likely a rib or wing bone) at the top left; a small, curved bone (likely a rib) at the top center; a large, curved bone (likely a rib) at the top right; a large, complex bone (likely a wing bone) at the center; a large, curved bone (likely a rib) at the bottom right; a large, complex bone (likely a wing bone) at the bottom center; a large, curved bone (likely a rib) at the bottom left; a small, curved bone (likely a rib) at the bottom center; a long, thin bone (likely a rib or wing bone) at the bottom left; a small, curved bone (likely a rib) at the bottom center.





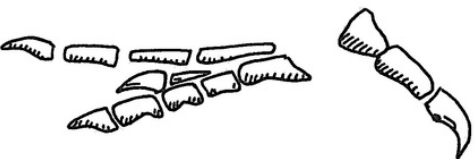

Skeleton References

Barone, R., Pavaux, C., Blin P.C. and Cuq, P., (1973): Atlas of Rabbit Anatomy. Paris: Masson et Cie.

Cohen, A., and Sarjeantson, D. 1996. A Manual for the Identification of Bird Bones from Archaeological Sites. London: Archetype Publications

Greene, E. C. 1935. The anatomy of the rat. New York: Hafner Pub.

Pales, L., and Lambert, C. 1971. Atlas ostéologique pour servir à l'identification des mammifères du Quaternaire, I. Les membres Herbivores. Paris: Éditions du CNRS

Pales, L., and Lambert, C. 1971. Atlas ostéologique pour servir à l'identification des mammifères du Quaternaire, I. Les membres Carnivores. Paris: Éditions du CNRS

Pales, L., and Garcia, M. A. 1981. Atlas ostéologique pour servir à l'identification des mammifères du Quaternaire, II. Tête – Rachis, Ceintures, scapulaire et pelvienne. Membres Herbivores. Paris: Éditions du CNRS

Pales, L., and Garcia, M. A. 1981. Atlas ostéologique pour servir à l'identification des mammifères du Quaternaire, II. Tête – Rachis, Ceintures, scapulaire et pelvienne. Membres Carnivores, Homme. Paris: Éditions du CNRS

Schmid E. 1972. Atlas of Animal Bones. Amsterdam: Elsevier Publishing Company.